

Role of Ultrasonography in the Diagnosis of Infantile Hypertrophic Pyloric Stenosis

PRASANTHI RAMESH GHANTA¹, SURESH VASANT PHATAK², VAISHALI BODHRAJ DHAWAN³, KB HARSHITH GOWDA⁴, SHREYA KHANDELWAL⁵

(CC) BY-NC-ND

Keywords: Cervix sign, Doughnut sign, Gastric outlet obstruction, Non bilious vomiting, Pyloric muscle

A 28-day-old male baby was brought by his mother with complaints of projectile non bilious vomitings after feeds, excessive crying, and decreased frequency of stools for three days. The baby was born at full-term by normal vaginal delivery to a primigravida. There was no history of fever/Neonatal Intensive Care Unit (NICU) admission/any significant complication at birth. The family history was unremarkable. The laboratory investigations were within normal limits with no alkalosis or hyperbilirubinaemia. The baby was referred to the department of radiology for Ultrasonography (USG). USG showed lengthening of the pyloric canal (measuring 21 mm in length) and thickened hypoechoic pyloric muscle (measuring approximately 5.4 mm in thickness), giving the classic cervix sign on the longitudinal section [Table/Fig-1a] and target of doughnut sign on transverse section [Table/Fig-1b]. A distended stomach was seen proximal to the pylorus [Table/Fig-1c]. These USG features fulfil the criteria for the diagnosis of Infantile Hypertrophic Pyloric Stenosis (IHPS). The diagnosis was confirmed during surgery.

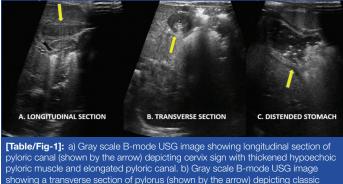

showing a transverse section of pylorus (shown by the arrow) depicting classic target sign/Doughnut sign of thickened pyloric muscle. c) Gray scale B-mode USG image showing distended stomach (shown by the arrow) proximal to the pyloric canal.

DISCUSSION

Infantile Hypertrophic Pyloric Stenosis (IHPS) is one of the common surgical conditions in the initial few months (typically between the second to sixth weeks) of postnatal life that presents classically with projectile non bilious vomitings, that occur after feeds or intermittently and failure to gain weight [1]. On clinical examination, the infant is normal at birth. This condition has an incidence of two to five in 1000 live births with male preponderance (M:F=4:1) and varying incidence among different ethnic groups, being more common in whites and less common in India [1]. The aetiology of the condition remains unknown, but a greater than five-fold increase of risk in first-degree relatives suggests a familial link [1]. The condition characteristically shows an elongated pyloric canal and thickened pyloric muscle that cannot relax, causing gastric outlet obstruction. Late clinical manifestations include dehydration, weight loss, jaundice, visible peristalsis, and a palpable olive-shaped lump in the epigastric region [2].

The USG criteria for IHPS include pyloric muscle thickness of >3 mm and pyloric canal length of >15 mm (>12 to 19 mm in different studies), and additional findings of proximally distended stomach showing active peristalsis, and redundant hyperechoic mucosa [2,3]. USG is a widely available non invasive imaging modality that can detect IHPS promptly after early clinical symptoms, and prevent delays in diagnosis until the late clinical manifestations (which make the infant a less suitable candidate for surgical procedures) develop. It also has the added advantage of being a dynamic study that can demonstrate the behaviour of the pyloric canal/muscle in real time [2]. The sensitivity of USG is operator dependent; however, when done by an experienced person, its sensitivity and specificity are high [3], obviating the need for radiography or barium studies and avoiding unwanted radiation to the newborn.

Differential diagnosis consists of infantile pylorospasm, gastroenteritis, and gastroesophageal reflux which are initially difficult to distinguish clinically, however, USG is the imaging modality of choice for IHPS. In doubtful cases, upper gastrointestinal barium studies can demonstrate string sign or double track sign in cases of IHPS [4]. Management includes primarily surgical management with pyloromyotomy (Ramstedt's pyloromyotomy) and supportive management [5].

CONCLUSION(S)

The present case showed the classic ultrasonographic signs and fulfilled the ultrasonographic diagnostic criteria for IHPS, obviating the need for further investigations and facilitated prompt treatment of the baby.

REFERENCES

- Hernanz-Schulman M. Infantile hypertrophic pyloric stenosis. Radiology. 2003;227(2):319-31. Doi: 10.1148/radiol.2272011329.
- [2] Dias SC, Swinson S, Torrão H, Gonçalves L, Kurochka S, Vaz CP, et al. Hypertrophic pyloric stenosis: Tips and tricks for ultrasound diagnosis. Insights into Imaging. 2012;3(3):247-50. Doi: 10.1007/s13244-012-0168-x.
- [3] Niedzielski J, Kobielski A, Sokal J, Krakós M. Accuracy of sonographic criteria in the decision for surgical treatment in infantile hypertrophic pyloric stenosis. Archives of Medical Science. 2011;7(3):508-11. Doi: 10.5114/aoms.2011.23419.
- [4] Fujimoto T. Infantile hypertrophic pyloric stenosis. Pediatric Surgery: General Principles and Newborn Surgery. 2020:841-53. Doi: 10.1007/978-3-662-43588-5_60.
- [5] Aspelund G, Langer JC. Current management of hypertrophic pyloric stenosis. InSeminars in Pediatric Surgery. 2007;16(1):27-33.

PARTICULARS OF CONTRIBUTORS:

- 1. Junior Resident, Department of Radiodiagnosis, Jawaharlal Nehru Medical College, Datta Meghe Institute of Medical Sciences, Sawangi, Wardha, Maharashtra, India.
- 2. Professor, Department of Radiodiagnosis, Jawaharlal Nehru Medical College, Datta Meghe Institute of Medical Sciences, Sawangi, Wardha, Maharashtra, India.
- 3. Associate Professor, Department of Radiodiagnosis, Jawaharlal Nehru Medical College, Datta Meghe Institute of Medical Sciences, Sawangi, Wardha, Maharashtra, India.
- 4. Junior Resident, Department of Radiodiagnosis, Jawaharlal Nehru Medical College, Datta Meghe Institute of Medical Sciences, Sawangi, Wardha, Maharashtra, India.
- 5. Junior Resident, Department of Radiodiagnosis, Jawaharlal Nehru Medical College, Datta Meghe Institute of Medical Sciences, Sawangi, Wardha, Maharashtra, India.

NAME, ADDRESS, E-MAIL ID OF THE CORRESPONDING AUTHOR:

Prasanthi Ramesh Ghanta, Flat No. 11, Meghe Heights 3, Jawaharlal Nehru Medical College Campus, DMIMS, Sawangi (Meghe), Wardha-442001, Maharashtra, India. E-mail: prasthi.g091@gmail.com

AUTHOR DECLARATION:

- Financial or Other Competing Interests: None
- Was informed consent obtained from the subjects involved in the study? Yes
- For any images presented appropriate consent has been obtained from the subjects. Yes

PLAGIARISM CHECKING METHODS: [Jain H et al.]

- Plagiarism X-checker: Aug 16, 2022
- Manual Googling: Dec 12, 2022
- iThenticate Software: Dec 16, 2022 (5%)

Date of Submission: Aug 12, 2022 Date of Peer Review: Oct 08, 2022 Date of Acceptance: Dec 17, 2022 Date of Publishing: Feb 01, 2023

ETYMOLOGY: Author Origin